









A study on sublabial transsphenoidal treatment of pituitary tumor under microscope with aid of endoscope

Yunchol Pak^{1*}, Xuejun Yang², Yongdok Kim¹, Chanhong Jong¹, Haksong Kim¹, Namhyok Lee¹, Songgun Kim¹ and Yongchol Kim¹

中华医学会神经外科学分会 CHINESE NEUROSURGICAL SOCIETY

Abstract

Background: A pituitary tumor is a tumor with a high incidence among brain tumors. Microscopic traditional STT approach with aid of endoscope has a high therapeutic effect and few complications.

Methods: The authors reviewed 146 patients who underwent STT resection of sellar masses between January 1, 2006, and December 31, 2013. From this group, 40 patients who underwent microscopic STT surgery with aid of endoscope were included in the study. In this series, there were many nonfunctional and Growth Hormone(GH) secreting adenoma. In the study group, tumor size ranged from 60 to 79 mm in 3 cases. Pathophysiological studies, tumor sizes, clinical outcomes, extent of resection, visual function and complication were estimated.

Results: In our study, gross-total resection(GTR) was achieved in 33 patients (82.5%), subtotal in 3 (7.5%), and partial in 4 (10%). Visual acuity were improved in 82.1%, while 17.9% were unchanged. Visual fields were improved in 81.2%. No deaths occurred in this cohort of patients.

Conclusions: Pituitary adenoma surgery under microscope with aid of endoscope is an effective treatment method, which results in high (> 90%) rates of resection. It is not associated with high rates of major complications and is safe when performed by experienced surgeons.

Keywords: STT approach, Endoscopic, Sellar, Pituitary surgery, Complication

Background

Pituitary adenomas comprise about 10-12% of all intracranial tumors [1]. The microscopic STT approach has been recognized as a less-invasive surgery for pituitary tumors [2, 3]. Endoscopic endonasal pituitary tumor surgery provides a more clear and panoramic view and made it possible to distinguish the boundary between the tumor, the cavernous sinus and the arachnoid membrane [4–10]. However, postoperative CSF leak and some infectious complications has not disappeared and has become a frequent complication [11–17]. Nasal septum bone flap is reported to very effective for restoration of dural defect in sellar area after tumor removal [18–22]. We describe

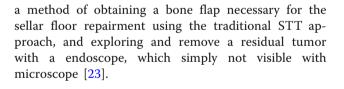

Method

Patient materials

This study was approved by the Neurosurgery Clinic of Pyongyang medical school hospital of the Kim Il Sung General University in DPRK. One hundred forty-five consecutive patients of pituitary adenomas treated between January 2006 and December 2013 with or/not endoscopic removal were retrospectively reviewed. All patients were treated by the same neurosurgeons. The patients, whose follow-up period was over one year, were 65 men and 81 women, with ages ranging from 20 to 65 years old (mean 46.6).



© The Author(s). 2018 **Open Access** This article is distributed under the terms of the Creative Commons Attribution 4.0 International License (http://creativecommons.org/licenses/by/4.0/), which permits unrestricted use, distribution, and reproduction in any medium, provided you give appropriate credit to the original author(s) and the source, provide a link to the Creative Commons license, and indicate if changes were made. The Creative Commons Public Domain Dedication waiver (http://creativecommons.org/publicdomain/zero/1.0/) applies to the data made available in this article, unless otherwise stated.

^{*} Correspondence: pakyunchol@163.com

¹Department of Neurosurgery, Pyongyang Medical School Hospital, Kim II Sung General University, Pyongyang, Democratic People's Republic of Korea Full list of author information is available at the end of the article

Among the 116 pituitary adenomas, 39 were growth hormone-secreting, 10 were prolactin-secreting, 3 were adrenocorticotropic hormone-secreting and 61 were nonfunctioning adenomas (Table 1). All 52 functioning adenomas were microadenomas and the others were macroadenomas (Table 1, Fig. 1). Eight patients had undergone previous surgeries, including transsphenoidal surgery in five patients, craniotomy in two patients, and both in one patient.

Data collected included observation of intraoperative CSF fistula, and postoperative complications including CSF fistula, meningitis and septal perforation.

Surgical technique

The patient is placed in supine position and have been administered general anesthesia. The surgeon stands on the right side of the patient and elevates the head of the operating table by 15 degrees and tilts the face about 30 degrees to the left. The gingivobuccal sulcus, septum and face skin around the mouth was sterile and draped. Then,the gingivobuccal sulcus and nasal septum were infiltrated with lidocaine hydrochloride(HCl) and 1/200000 adrenaline. A horizontal sublabial incision was made to the depth of the periosteum of the maxilla, which was elevated superiorly to the pyriform aperture, the anterior nasal spine and the anterior angle of the nasal septum.

The anterior edge of the cartilaginous nasal septum was incised by a blade, and the mucous membrane was peeled from the cartilaginous and the osseous nasal septum by using a peeler so that it opened the mucosa sideways. The cartilaginous nasal septum was peeled to the right for repairment later. The Hardy speculum was inserted and the nasal mucosa of the deep part was separated from the deep osseous nasal septum. Bone nasal septum flap were reserved for restoration of sellar floor after the main procedure. Make sure that both blade of the Hardy speculum are placed symmetrically in the midline (Fig. 2a). Next, using the surgical microscope found the natural ostium of the sphenoidal sinus, and removed the sphenoidal bones with a punch(Fig. 2b).

Table 1 Pathology

	(achorog)					
Group	Non- functioning	GH	Prolactin	ACTH	Mixed	Etc
Control $(n = 105)$	45 (42.9)	25 (23.8)	5 (4.8)	2 (1.9)	3 (2.8)	25 (23.8)
Study (n = 40)	16 (40.0)	14 (35.0)	5 (12.5)	1 (2.5)		4 (10.0)

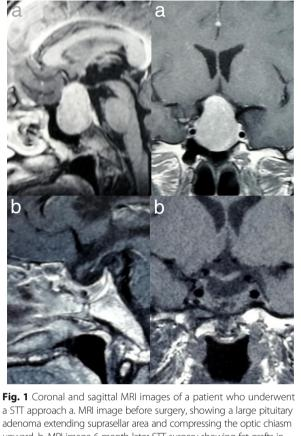

a STT approach a. MRI image before surgery, showing a large pituitary adenoma extending suprasellar area and compressing the optic chiasm upward, b. MRI image 6 month later STT surgery showing fat grafts in the sella turcica and sphenoid sinus. The diaphragm sellae has descended into the sellar cavity and revealed complete disappearance of the tumor in the sellar and suprasellar region

If there was an interstitial wall within the sphenoidal sinus, it will also be removed to reach the sellar floor using rongeur and a fine chisel (Fig. 2c). The dura was revealed (Fig. 2d). The test puncturing is performed with an injector of long needle to check whether or not there is a cyst or an aneurysm, and the sellar dura was dissected (Fig. 2e). The tumor was removed using suction and various types of ring curette (Fig. 2f).

Although the tumor is small, the lesion was re-examined and the residual tumor was removed under the endoscopic view. If the tumor is large and cannot be found under the microscope, using an 30 ° and 75 °endoscope searched and removed the residual tumor. The fascia that was harvested from the lateral femur was filled in the sellar space and restored to the bony nasal septum which was remained for the repairment of sellar defect [24]. The cartilaginous nasal septum was restored to the midline and the nasal mucosa was returned to its original position. Nasal

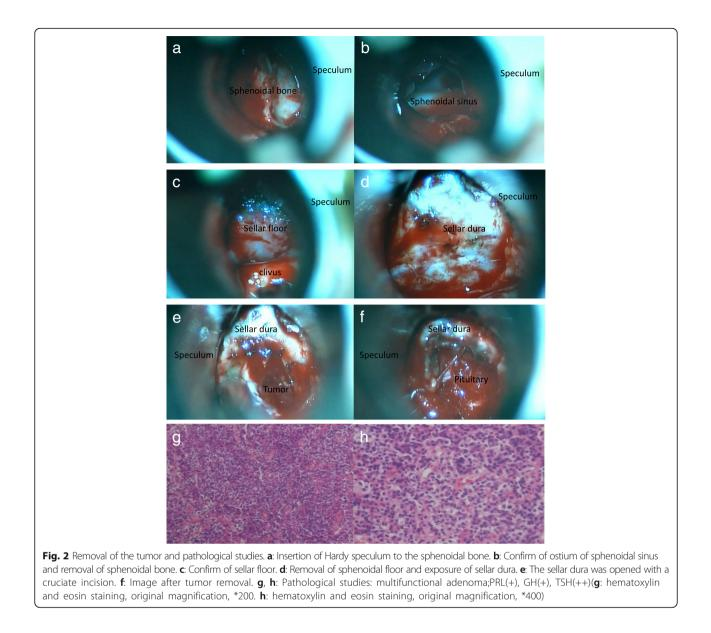

cavity was filled with gauze of ointment to fix the nasal mucosa and inserted the air tube to allowed to nasal breathing. Finally, sutured gingivobuccal mucosa. The filling material was removed 3 days after surgery.

Evaluation method Pathology

In this series, pituitary adenomas were classified according to immunohistochemical staining patterns

Table 2 Size of tumor

Group	~ 9	10~ 19	20~ 29	30~ 39	40~49	50~ 59	60~ 69	70~ 79
Control (<i>n</i> = 106)	8(7.5)	12(11.3)	54(50.9)	26(24.5)	4(3.8)	2(1.9)		
Study (n = 40)	1(2.5)	5(12.5)	8(20.0)	17(42.5)	5(12.5)	1(2.5)	1(2.5)	2(5.0)

[25]. In the study group, the number of nonfunctioning(40.0%) and GH adenoma(35.0%) was large and the number of nonfunctioning adenoma(42.9%) was large in the control group (Fig. 2g, h, Table 1).

Size of tumor

All patients underwent contrast - enhanced computed tomography(CT) and/or magnetic resonance imaging(MRI)

Table	3	Tumor	removal	grade
-------	---	-------	---------	-------

Tuble 9 Futtion removal glade					
Group	Total removal	Subtotal removal	Partial removal		
Control(n = 106)	75(70.8)	16(15.1)	15(14.1)		
Study(=40)	33(82.5)**	3(7.5)	4(10.0)		

**(p < 0.01)

Table 4 Change of visual acuity

Group	The number of defected eye Before surgery	The number of improved eye After surgery
Control(n = 212)	138(100.0)	112(81.1)
Study (<i>n</i> = 80)	56(100.0)	46(82.1)

n: The number of eye

 Table 6 Therapy efficiency

Group	Cure	Good	No change	Worse	Death	Efficacy (%)
Control $(n = 106)$	78(73.6)	20(18.9)	5(4.7)	1(0.9)	2(1.9)	92.5
Study $(n = 40)$	35(87.5)	4(10.0)	1(2.5)			97.5*

*(p < 0.05)

before surgery. The tumor size was defined as the greatest diameter of lesion on MRI. In the study group, the number of 30 to 39 mm size(42.5%) was large and the number of 20 to 29 mm(50.9%) was large in the control group (Fig. 1a, Table 2).

Tumor removal

Two surgical technique, including the traditional microscopic STT approach(72.6%) and microscopic STT approach with aid of endoscope(27.4%) were utilized to remove the sellar tumors.

The extent of tumor removal was assessed by MRI after 6 months to confirm the survival of the tumor (Fig. 1b, Table 3).

Change of visual function

We compared the preoperative and postoperative 7th day's visual acuity and visual field tests to determine the treatment effect (Tables 4 and 5).

Statistical method

Chi Square Test and Fisher's Exact Test was used. A p value< 0.05 was considered significant difference.

Result

As shown in Table 3, in the study group, GTR was archived in 33 patients(82.5%) and in the control group was 75 patients(70.8%). There was no significant difference in visual function improvement between the two groups (Tables 4 and 5).

Table 5 Change of visual field

Group	The number of defected eye Before surgery	The number of improved eye After surgery
Control($n = 212$)	144(100.0)	116(80.5)
Study (n = 80)	64(100.0)	52(81.2)
n.The number of eve		

n:The numberof eye

Surgical outcomes

Treatment efficacy was significantly higher in the study group(97.5%) than in the control group(92.5%)(Table 6).

Postoperative complication

As shown in Table 7, postoperative complication was recognized in the control group and there were no complications in the study group. The patients with postoperative complications in the control group were reoperation patients.

Discussion

Since the end of the 2000s, we have begun surgery on pituitary tumors by combination of endoscopes with traditional STT approach. With aid of overseas Korean, we achieved the part of rigid endoscope, light source and air drill. Based on this, using the 0 °, 30 ° and 75° endoscope we have decided to remove residual tumor which couldnot be removed with traditional STT approach and adopted it into practice [26].

As a result of applying this method to surgery, the treatment was more effective. Although fully endoscopic endonasal surgery regards to minimally invasive method to the patients and has a higher treatment efficacy, there are still some issues to be solved in many aspects such as postoperative CSF rhinorrhea and infection. In addition, dural substitute and fibrin glue etc. used in endoscopic surgery were all imported, so it did not fit our situation [27].

Therefore, we tried to improve the tumor removal efficiency by combining endoscopes of various angles with traditional STT approach. As shown in the results of the study, the operative efficiency was high and the postoperative complications such as CSF leakage and meningitis were still few [14, 15, 28–30].

Group	Rhinorrhea	Meningitis	Septal perforation
Control(n = 106)	1(0.94)	1(0.94)	1(0.94)
Study(=40)	0(0.0)	0(0.0)	0(0.0)

Conclusion

STT surgery to the pituitary tumor combined with endoscope is still a significant surgical procedure. Especially postoperative complications are extremely low. It is a very economical surgical approach that allows you to achieve great success with a little cost. It is also helpful to extract a tumor that can not be seen under a microscope.

Abbreviations

ACTH: Adrenocorticotrophic hormone; CSF: Cerebrospinal fluid; CT: Computed tomography; DPRK: Democratic people's republic of korea; GH: Growth hormone; GTR: Gross total resection; HCI: Hydrochloride; MRI: Magnetic resonance imaging; PA: Pituitary adenoma; STT: Sublabial transseptal transsphenoidal

Acknowledgements

We would like to thank Dr. Jianhua Xiong Department of Neurosurgery, General Hospital, Tianjin Medical University, Tianjin, China, for his suggestion in preparing this article.

Funding

Not applicable.

Availability of data and materials

The authors declare that the data supporting the findings of this study are available within the article.

Author's contributions

YP, XY and Yongdok Kim reviewed the patient records from hospital, participated in drafted the manuscript. HK participated in the design of the study. NL and SK conceived of the study, and participated in its design and coordination and CJ and Yongchol Kim helped to draft the manuscript. All authors read and approved the final manuscript.

Ethics approval and consent to participate

Not applicable.

Consent for publication

Not applicable.

Competing interests

The authors declare that they have no competing interests.

Author details

¹Department of Neurosurgery, Pyongyang Medical School Hospital, Kim II Sung General University, Pyongyang, Democratic People's Republic of Korea. ²Department of Neurosurgery, General Hospital, Tianjin Medical University, Tianjin, China.

Received: 9 April 2018 Accepted: 5 July 2018 Published online: 03 September 2018

References

- Oruckaptan HH, Senmevsim O, Ozcan OE, et al. Pituitary adenomas: results of 684 surgically treated patients and review of the literature. Surg Neurol. 2000;53:211–9.
- Dallapiazza R, Bond AE, Grober Y, Louis RG, Payne SC, Oldfield EH, Jane JA Jr. Retrospective analysis of a concurrent series of microscopic versus endoscopic transsphenoidal surgeries for Knosp grades 0–2 nonfunctioning pituitary macroadenomas at a single institution. J Neurosurg. 2014;121:511–7.
- Gao Y, Zhong C, Wang Y, Xu S, Guo Y, Dai C, Zheng Y, Wang Y, Luo Q, Jiang J. Endoscopic versus microscopic transsphenoidal pituitary adenoma surgery: a meta-analysis. World J Surg Oncol. 2014;12:94.
- Dhandapani S, Singh H, Negm HM, Cohen S, Anand VK, Schwartz TH. Cavernous sinus invasion in pituitary adenomas: systematic review and pooled data meta-analysis of radiologic criteria and comparison of endoscopic and microscopic surgery. World Neurosurg. 2016;96:36–46.

- Elhadi AM, Hardesty DA, Zaidi HA, Kalani MY, Nakaji P, White WL, Preul MC, Little AS. Evaluation of surgical freedom for microscopic and endoscopic transsphenoidal approaches to the Sella. Neurosurgery. 2015; 11(Suppl 2):69–78.
- Jane JA Jr, Dumont AS, Sheehan JP, Laws ER Jr. Inactive Adenomas. In: Tonn J-C, Westphal M, Rutka JT, Grossman SA, editors. Neuro-oncology of CNS tumors. United States of America: Springer; 2006. p. 184.
- Juraschka K, Khan OH, Godoy BL, Monsalves E, Kilian A, Krischek B, Ghare A, Vescan A, Gentili F, Zadeh G. Endoscopic endonasal transsphenoidal approach to large and giant pituitary adenomas: institutional experience and predictors of extent of resection. J Neurosurg. 2014;121:75–83.
- Singh H, Essayed WI, Cohen-Gadol A, Zada G, Schwartz TH. Resection of pituitary tumors: endoscopic versus microscopic. J Neuro-Oncol. 2016;130: 309–17.
- Wagenmakers MA, Boogaarts HD, Roerink SH, Timmers HJ, Stikkelbroeck NM, Smit JW, van Lindert EJ, Netea-Maier RT, Grotenhuis JA, Hermus AR. Endoscopic transsphenoidal pituitary surgery: a good and safe primary treatment option for Cushing's disease, even in case of macroadenomas or invasive adenomas. Eur J Endocrinol. 2013;169:329–37.
- Zoli M, Milanese L, Bonfatti R, Sturiale C, Pasquini E, Frank G, Mazzatenta D. Cavernous sinus invasion by pituitary adenomas: role of endoscopic endonasal surgery. J Neurosurg Sci. 2016;60:485–94.
- Ammirati M, Wei L, Ciric I. Short-term outcome of endoscopic versus microscopic pituitary adenoma surgery: a systematic review and metaanalysis. J Neurol Neurosurg Psychiatry. 2013;84:843–9.
- de Divitiis E, Laws ER, Giani U, Iuliano SL, de Divitiis O, Apuzzo ML. The current status of endos-copy in transsphenoidal surgery: an international survey. World Neurosurg. 2015;83:447–54.
- Goudakos JK, Markou KD, Georgalas C. Endoscopic versus microscopic transsphenoidal pituitary surgery: a systematic review and meta-analysis. Clin Otolaryngol. 2011;36:212–20.
- Halvorsen H, Ramm-Pettersen J, Josefsen R, Rønning P, Reinlie S, Meling T, Berg-Johnsen J, Bollerslev J, Helseth E. Surgical complications after transsphenoidal microscopic and endoscopic surgery for pituitary adenoma: a consecutive series of 506 procedures. Acta Neurochir. 2014;156:441–9.
- Magro E, Graillon T, Lassave J, Castinetti F, Boisson-neau S, Tabouret E, Fuentes S, Velly L, Gras R, Dufour H. Complications related to the endoscopic endonasal transsphenoidal approach for nonfunc-tioning pituitary macroadenomas in 300 consecutive patients. World Neurosurg. 2016;89: 442–53.
- Mortini P. Cons: endoscopic endonasal transsphenoidal pituitary surgery is not superior to microscopic transsphenoidal surgery for pituitary adenomas. Endocrine. 2014;47:415–20.
- Tabaee A, Anand VK, Brown SM, Lin JW, Schwartz TH. Algorithm for reconstruction after endoscopic pituitary and skull base surgery. Laryngoscope Database. 2007; https://doi.org/10.1097/MLG.0b013e31805c08c5
- Cappabianca P, Cavallo LM, Esposito F, Valente V, Divitiis E. Sellar repair in endoscopic endonasal transsphenoidal surgery: results of 170 cases. Neurosurgery Database. 2002; https://doi.org/10.1227/01.NEU.0000309112. 17087.28
- Esposito F, Dusick JR, Fatemi N, Kelly DF. Graded repair of cranial base defects and cerebrospinal fluid leaks in transsphenoidal surgery. Operative Neurosurgery Database. 2007; https://doi.org/10.1227/01.NEU.0000255354. 64077.66
- Romero AC, Nora JE, Topczewski TE, Aguiar PH, Alobid I, Rodriguéz EF. Cerebrospinal fluid fistula after endoscopic transsphenoidal surgery: experience in a spanish center. SciELO Database. 2010; https://doi.org/ 10.1590/S0004-282X2010000300017
- Sciarretta V, Mazzatenta D, Ciarpaglini R, Pasquini E, Farneti G, Frank G. Surgical repair of persisting CSF leaks following standard or extended endoscopic transsphenoidal surgery for pituitary tumor. Thieme Database. 2010; https://doi.org/10.1055/s-0029-1246161
- Zanation AM, Carrau RL, Snyderman CH, Germanwala AV, Gardner PA, Prevedello DM, et al. Nasoseptal flap reconstruction of high flow intraoperative cerebral spinal fluid leaks during endoscopic skull base surgery. Ingenta Database. 2009; https://doi.org/10.2500/ajra.2009.23.3378
- 23. Jho HD, Carrau RL. Endoscopy assisted transphenoidal surgery for pituitary adenoma. Technical note. Acta Neurochirurgica. 1996;138(12):1416–25.
- Uygur ER, et al. Sublabial Transseptal Approach to Pituitary Adenomas with Special Emphasis on Rhinological Complications. Turkish Neurosurgery. 2008;18(4):425–30.

- McCutcheon IE. Pituitary tumors in oncology. In: DeMonte F, Gilbert MR, Mahajan A, McCutcheon IE, editors. Tumors of the brain and spine. United States of America: Springer; 2007. p. 193–4.
- 26. Kerr PB, Oldfield EH. Sublabial-endonasal approach to the Sella turcica. J Neurosurg. 2008;109(1):153–5.
- Levi V, et al. Microscopic versus endoscopic transsphenoidal surgery for pituitary adenoma: analysis of surgical safety in 221 consecutive patients. John Wiley & Sons Ltd _ Clinical Otolaryngology. 2016;42: 439–94.
- Spencer WR, Levine JM, Couldwell WT, et al. Approaches to the sellar and parasellar region: a retrospective comparison of the endonasal-transsphenoidal and sublabial-transsphenoidal approaches. Otolaryngol Head Neck Surg. 2000; 122(3):367–9.
- Urquhart AC, Bersalona FB, Ejercito VS, et al. Nasal septum after sublabial transseptal transsphenoidal pituitary surgery. Otolaryngol Head Neck Surg. 1996;115(1):64–9.
- Zaidi HA, Awad AW, Bohl MA, Chapple K, Knecht L, Jahnke H, White WL, Little AS. Comparison of outcomes between a less experienced surgeon using a fully endoscopic technique and a very experienced surgeon using a microscopic transsphenoidal technique for pituitary adenoma. J Neurosurg. 2016;124:596–604.

Ready to submit your research? Choose BMC and benefit from:

- fast, convenient online submission
- thorough peer review by experienced researchers in your field
- rapid publication on acceptance
- support for research data, including large and complex data types
- gold Open Access which fosters wider collaboration and increased citations
- maximum visibility for your research: over 100M website views per year

At BMC, research is always in progress.

Learn more biomedcentral.com/submissions

